

Patient Demographics

Name: Kathy H
Age: Currently, 56
Ethnicity: Caucasian
Occupation: Housewife, 2 kids
Marital status: Married
Family history: Nil



www.sscfatlanta.com

Introduction-Background

- Chief Dental Complaint: Currently, mobile teeth. Mobility has been progressing significantly over 20 years of maintenance care at Dr. Vlass's office
- Referral for mobile teeth and gingival recession
- Reason for Initial Visit: Age 35 – Exam, prophylaxis, no concerns
- Oral Image and expectation: No concerns

www.sscfatlanta.com

Extra-Oral (Rest, smile, laugh)



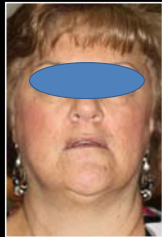

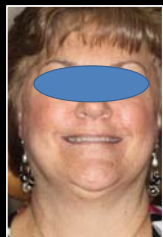

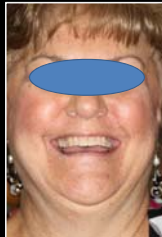

ta.com

Periodontal: GI/PI/Recession/Frena/Other



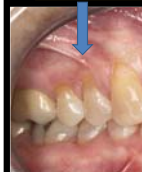

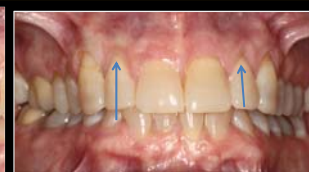

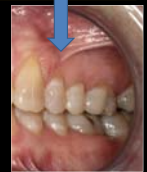

1. Maxillary left and right frena
2. Gingival recession, maxilla
3. Marginal inflammation
4. Butressing bone

www.sscfatlanta.com

Periodontal Images - Lingual



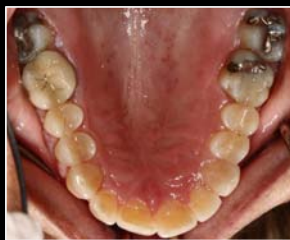

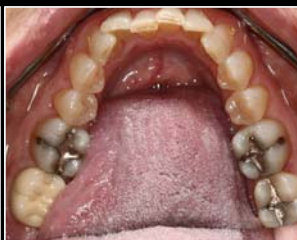

www.sscfatlanta.com

Radiographs - FMX



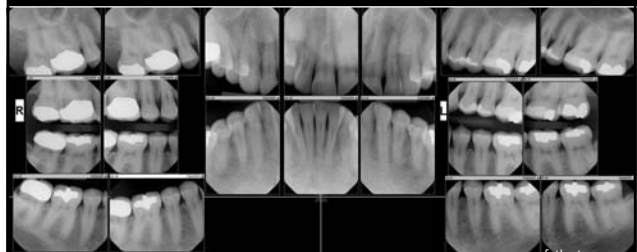

www.sscfatlanta.com

Lateral Cephalometric



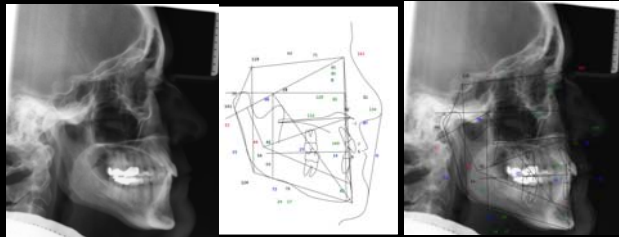

www.sscfatlanta.com

Images: Casts - Facial



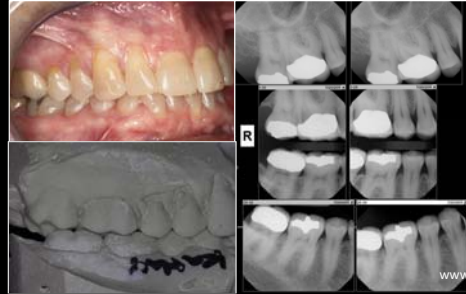

www.sscfatlanta.com

Images: Casts - Lingual



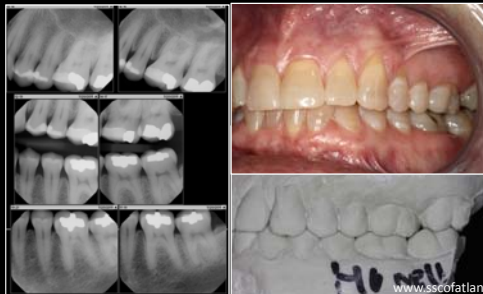

www.sscfatlanta.com

Images: Composite – Casts, Radiographs



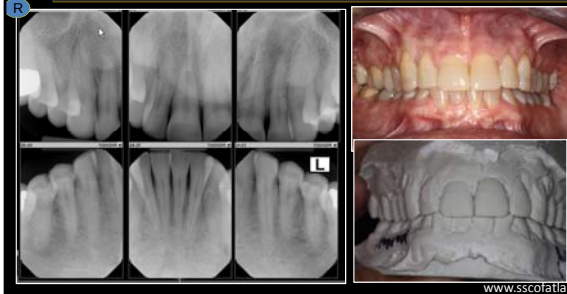

www.sscfatlanta.com